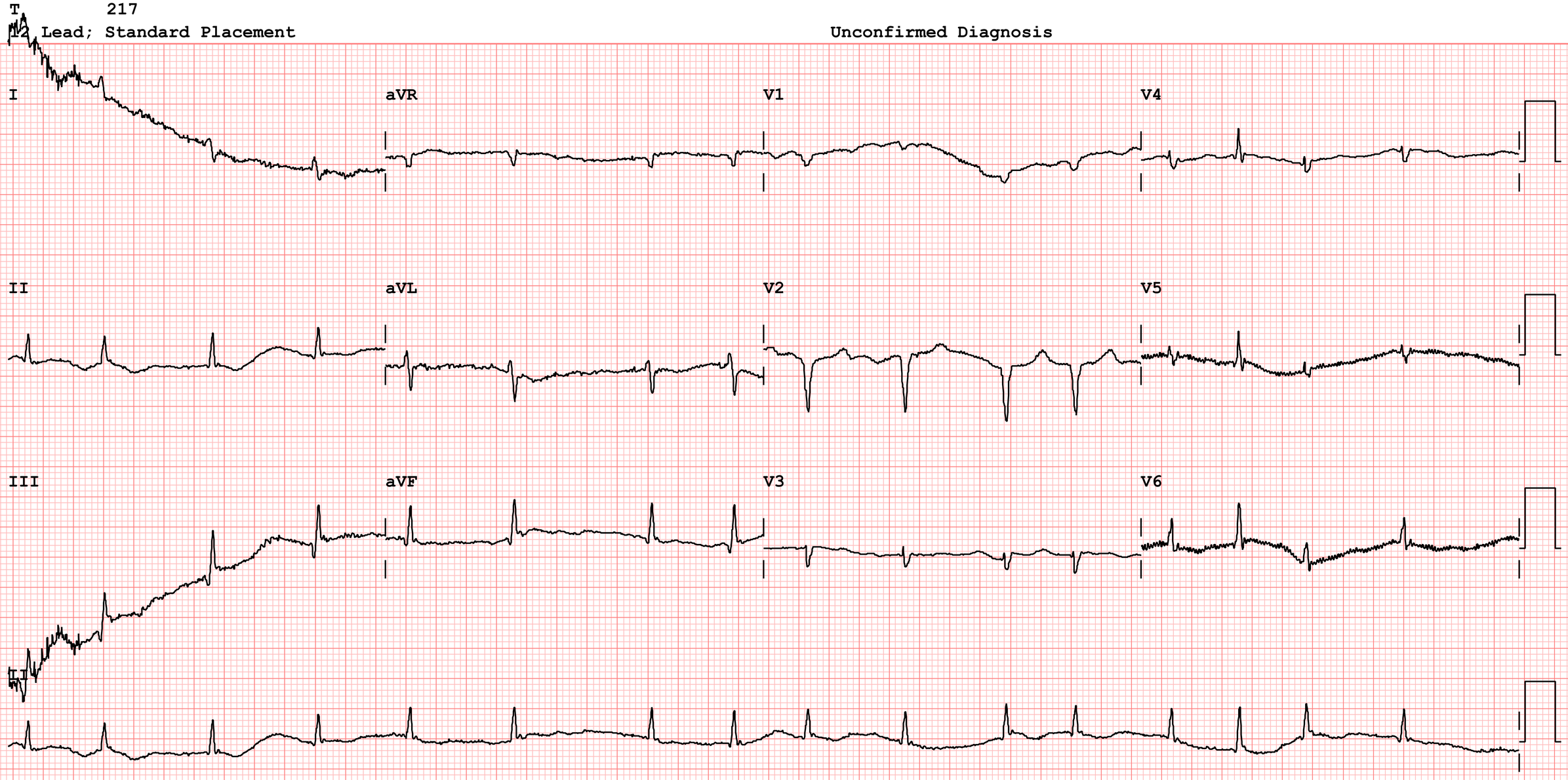
GUNDA RADHAMMA 30/11/2022 12:42:32

76 Years Female SRINIVASA HEART CENTRE,HNK,WGL.

Rate	103	. ATRIAL FIBRILLATION.....? atrial activity
RR	583	. VENTRICULAR TACHYCARDIA, UNSUSTAINED.....sequence of 3 or more V complexes
PR		. ANTEROSEPTAL INFARCT, AGE INDETERMINATE.....Q >35mS, T neg, V1-V2
QRSD	83	. MINIMAL ST ELEVATION, INFERIOR LEADS.....ST >0.06mV, II III aVF
QT	375	. LATERAL LEADS ARE ALSO INVOLVED.....lat Q or ST-T abnormalities
QTcB	491	. ARTIFACT IN LEAD(S) II,III,aVR,aVL,aVF,V1,V2,V5,V6 AND BASELINE WANDER IN LEAD(S)
QTcF	449	I,III,aVR,aVL,aVF,V1,V5
--AXIS--		
P		
QRS	105	
T	217	

- ABNORMAL ECG -

12 Lead; Standard Placement Unconfirmed Diagnosis



Device: Speed: 25 mm/sec Limb: 10 mm/mV Chest: 10.0 mm/mV F 60~ 0.15-150 Hz 100B CL P?